CHALLA CHANDRAREDDY 17/06/2024 11:39:40

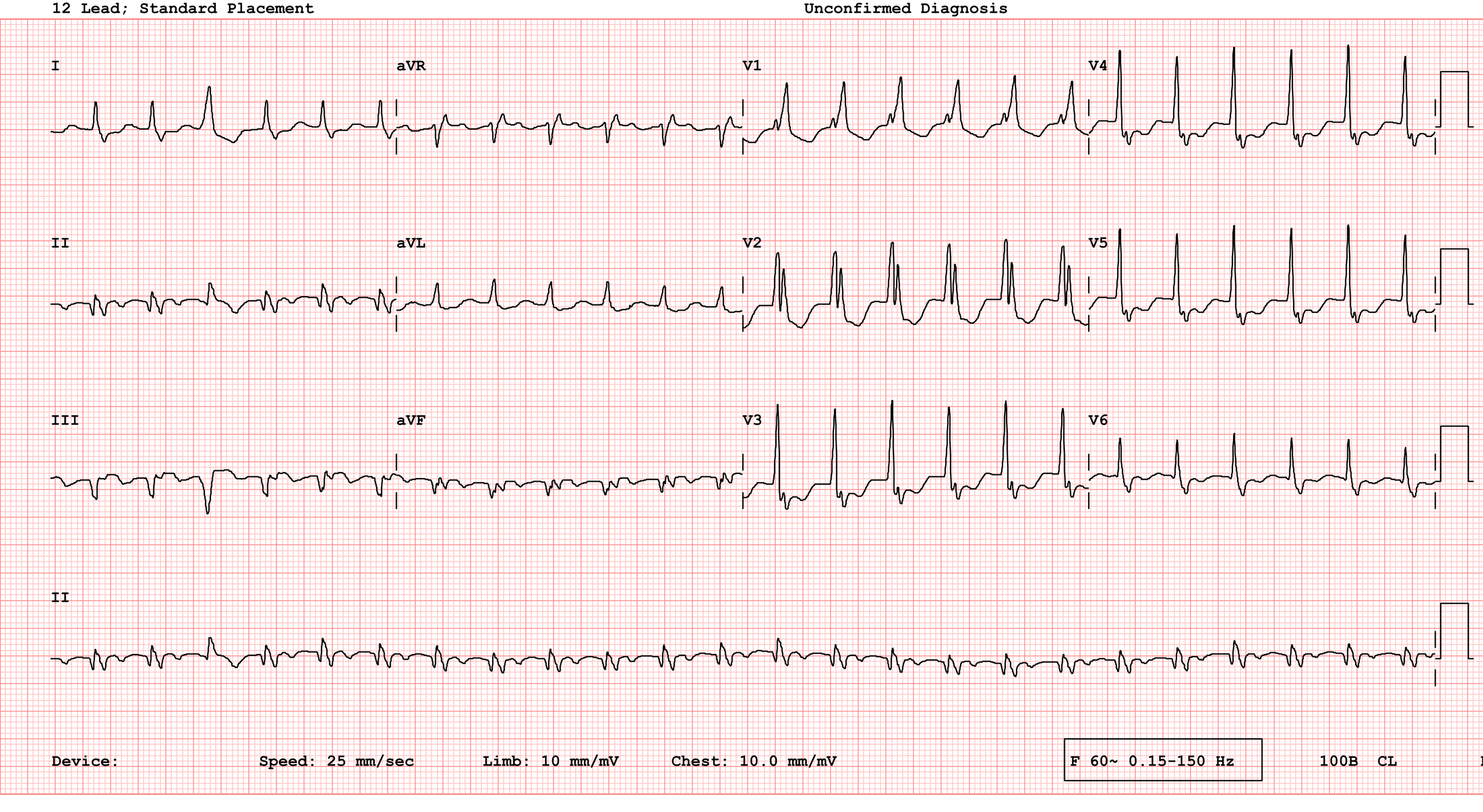
77 Years Male SRINIVASA HEART CENTRE,HNK,WGL.

Rate	145	. WIDE-QRS TACHYCARDIA.....V-rate>(220-age), QRSd>120
RR	414	. RIGHT BUNDLE BRANCH BLOCK.....QRSd>120, terminal axis(90,270)
PR		
QRSD	136	
QT	311	
QTcB	483	
QTcF	417	
--AXIS--		
P		
QRS	-37	
T		

- ABNORMAL ECG -

>>> Very High Heart Rate <<<

12 Lead; Standard Placement Unconfirmed Diagnosis



Device: Speed: 25 mm/sec Limb: 10 mm/mV Chest: 10.0 mm/mV F 60~ 0.15-150 Hz 100B CL P?